

Fig. 1

MMP-8 IS ELEVATED IN ACNE LESIONS (L), AS COMPARED WITH UNINVOLVED ADJACENT SKIN (C) AND IS REDUCED BY TOPICAL RA (0.1%)

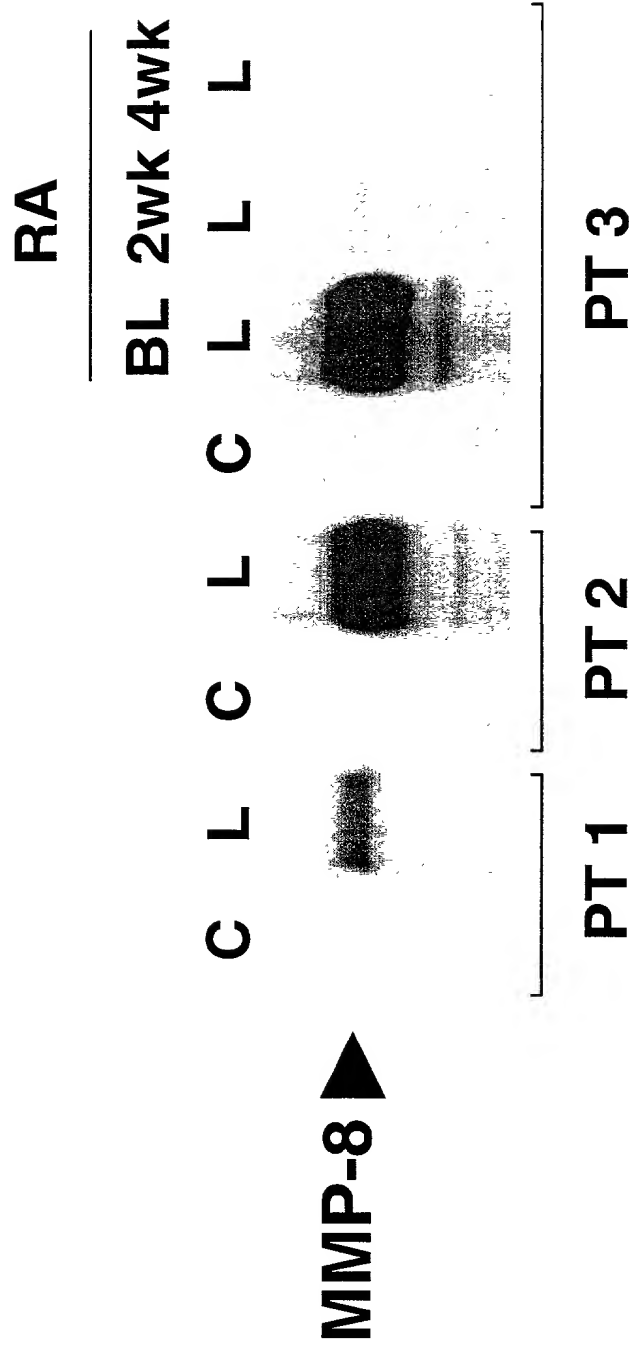

Fig. 2A

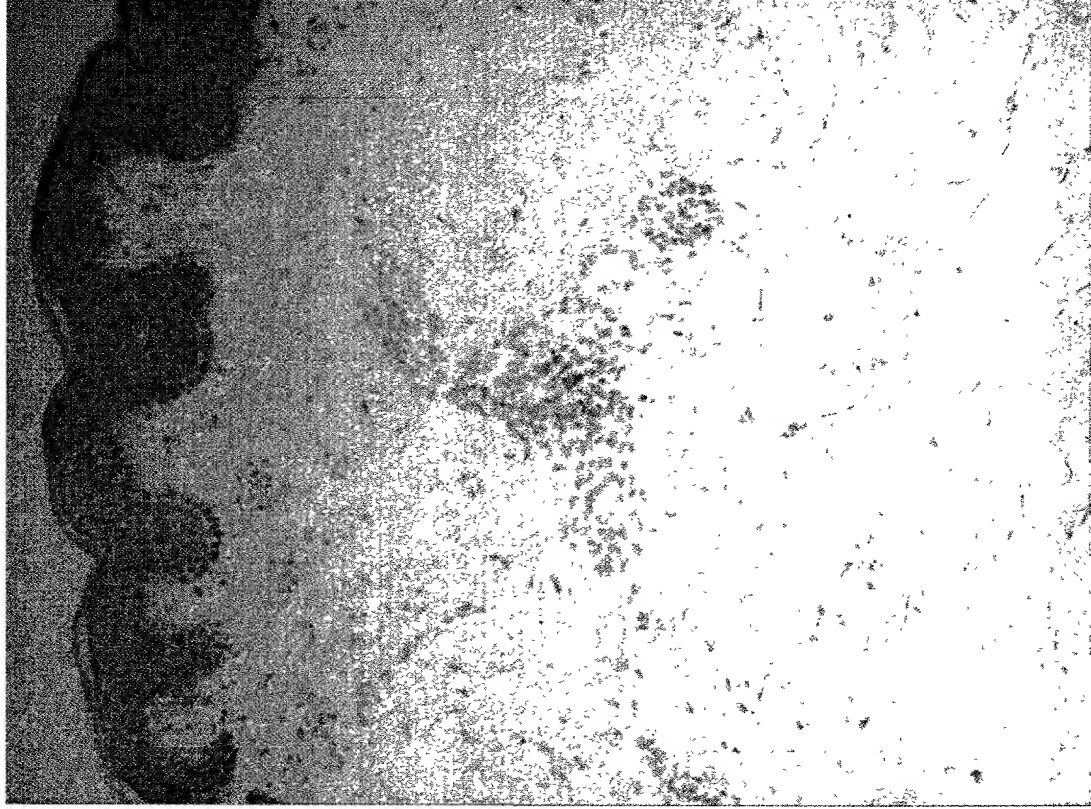

Fig. 2B

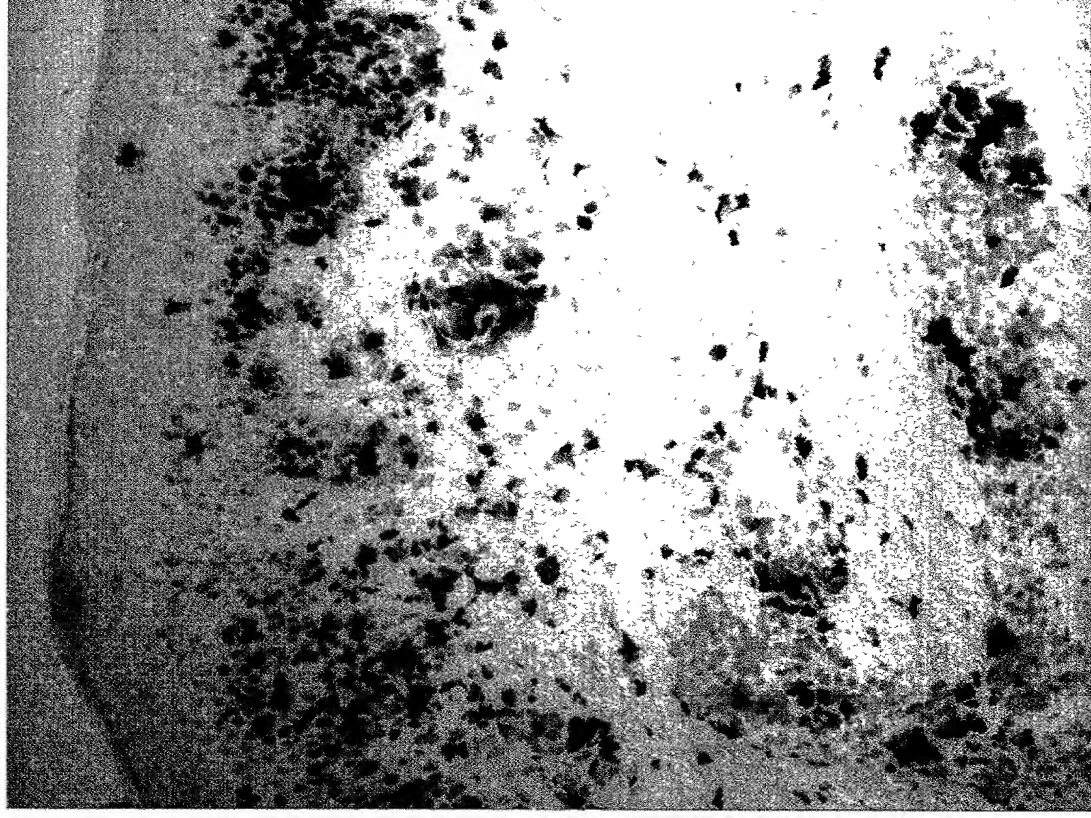

Fig. 3A

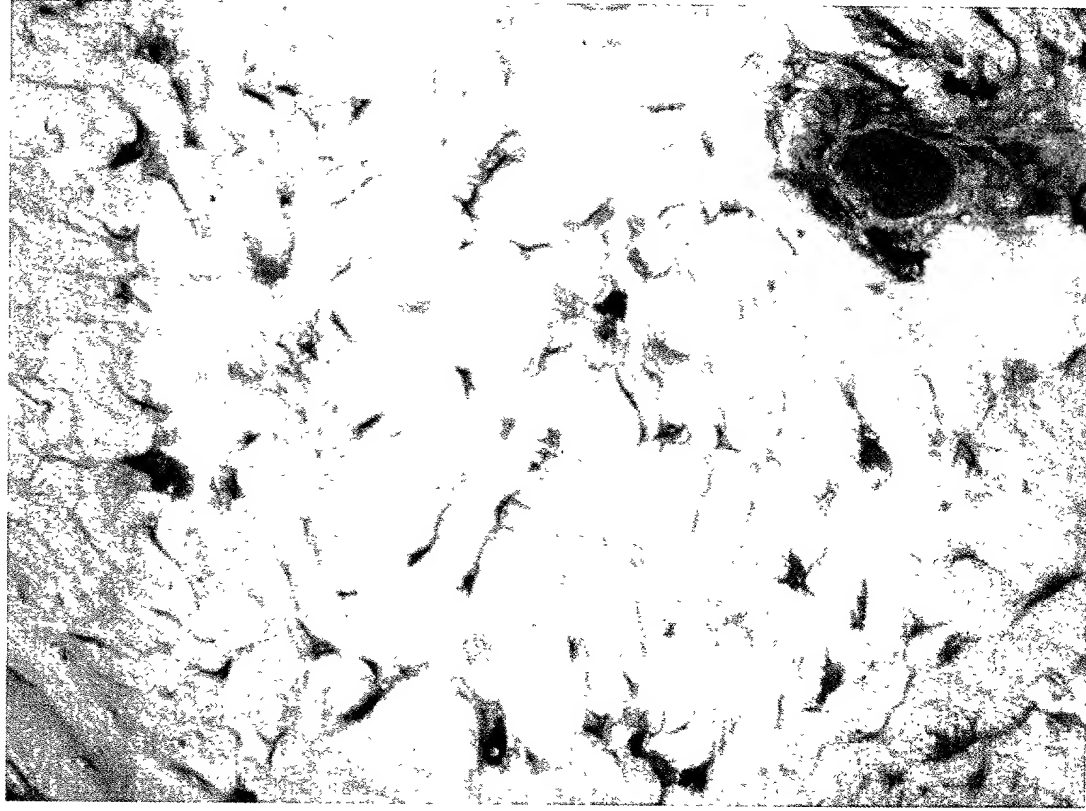

Fig. 3B

Fig. 4A



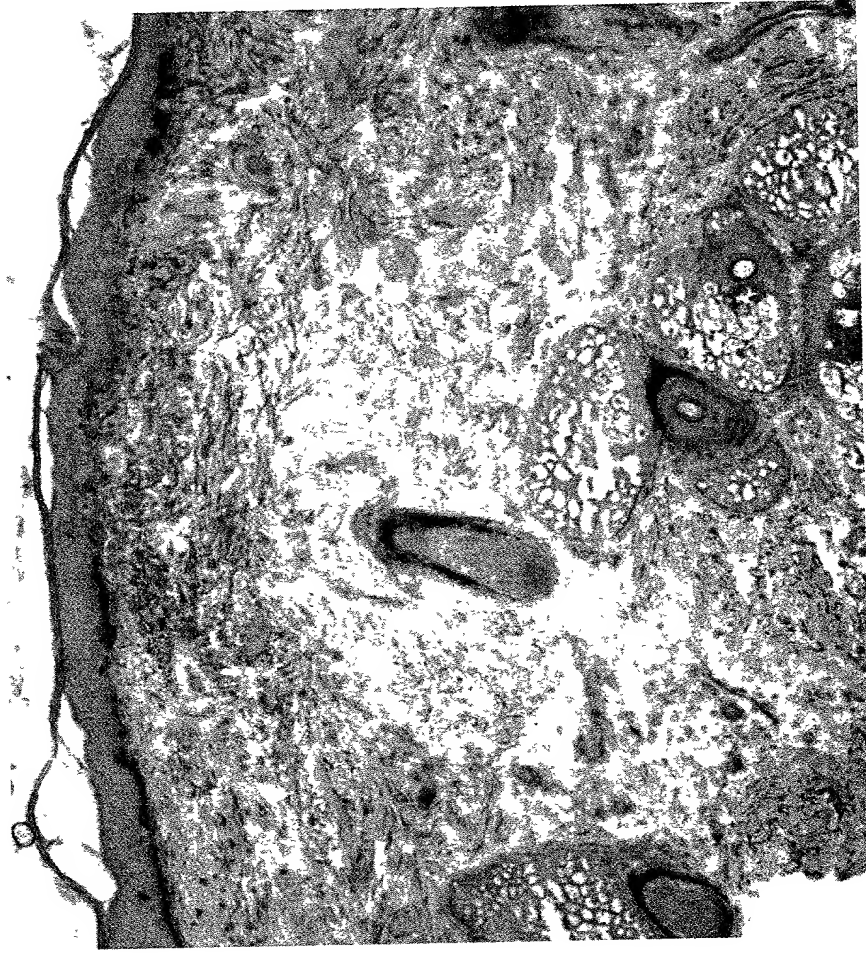

Fig. 4B



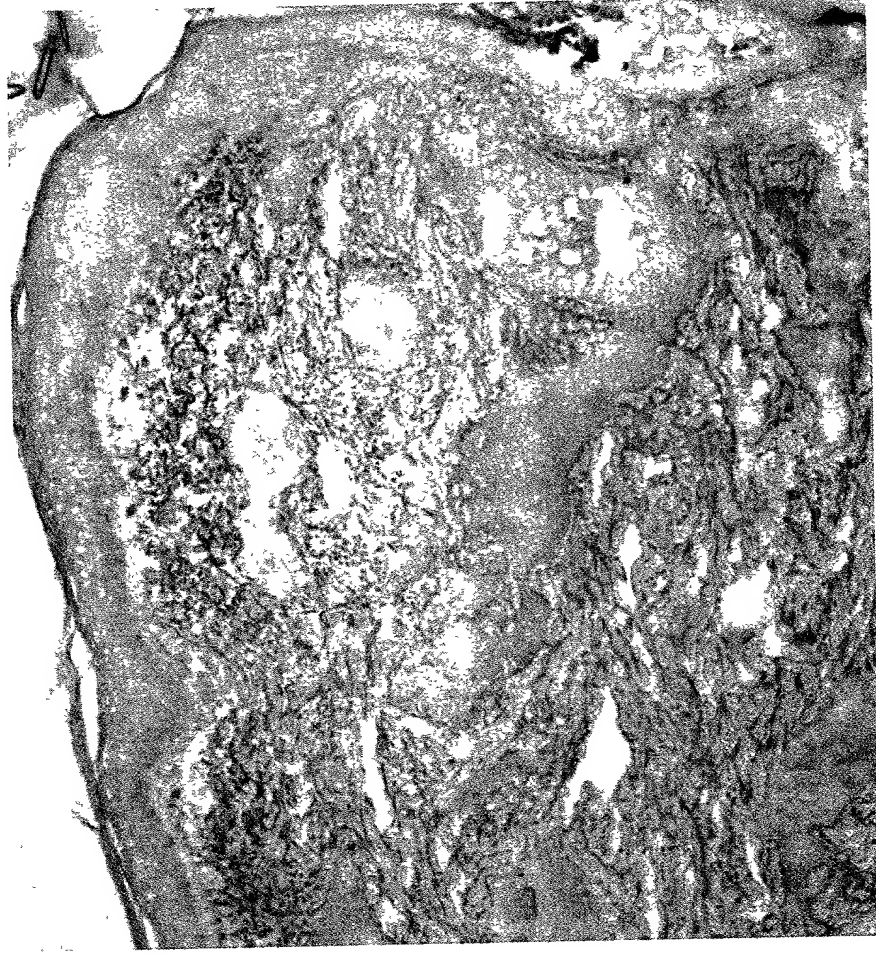

Fig. 5B

Fig. 5A



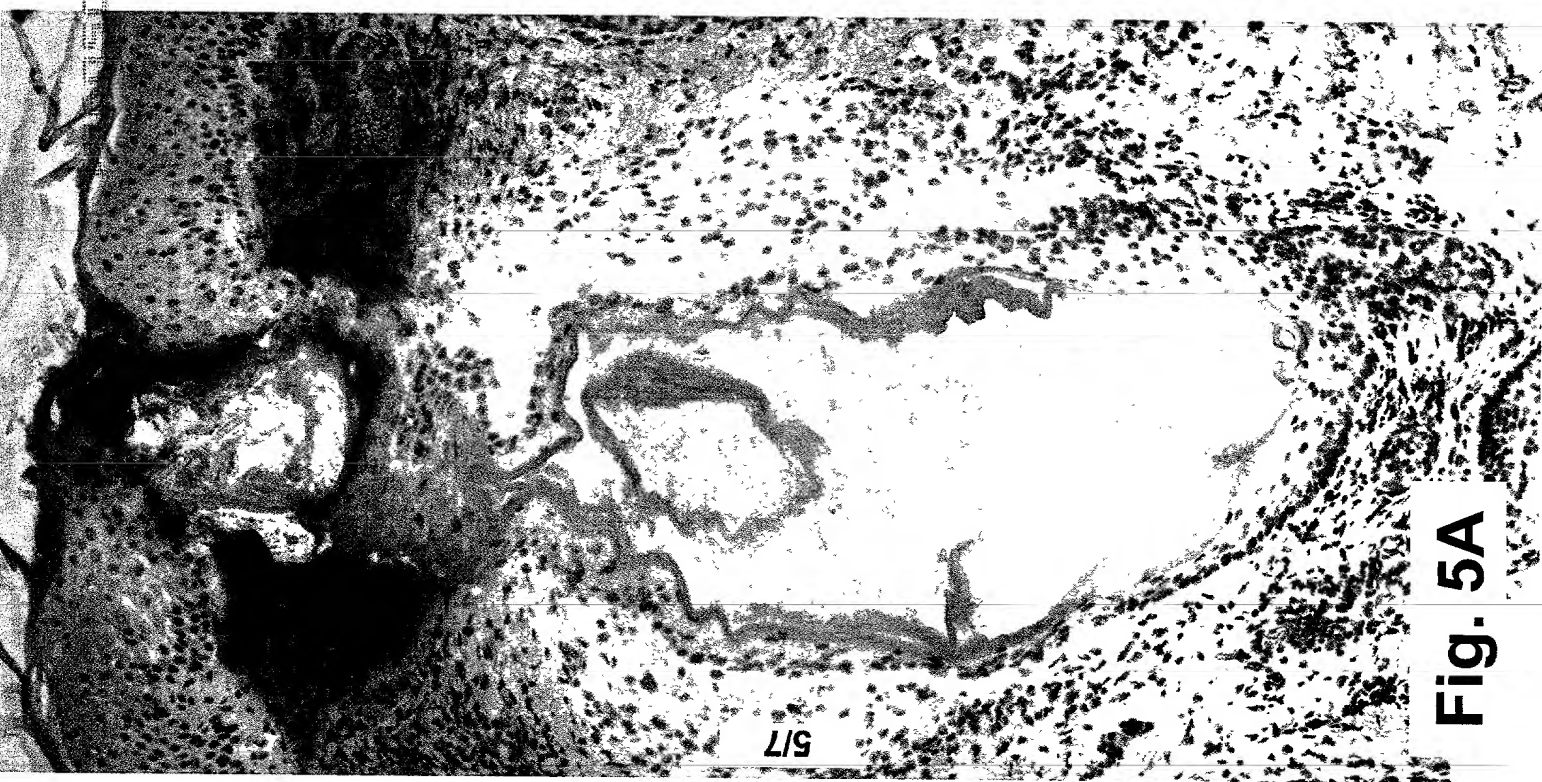

5/7

Fig. 6

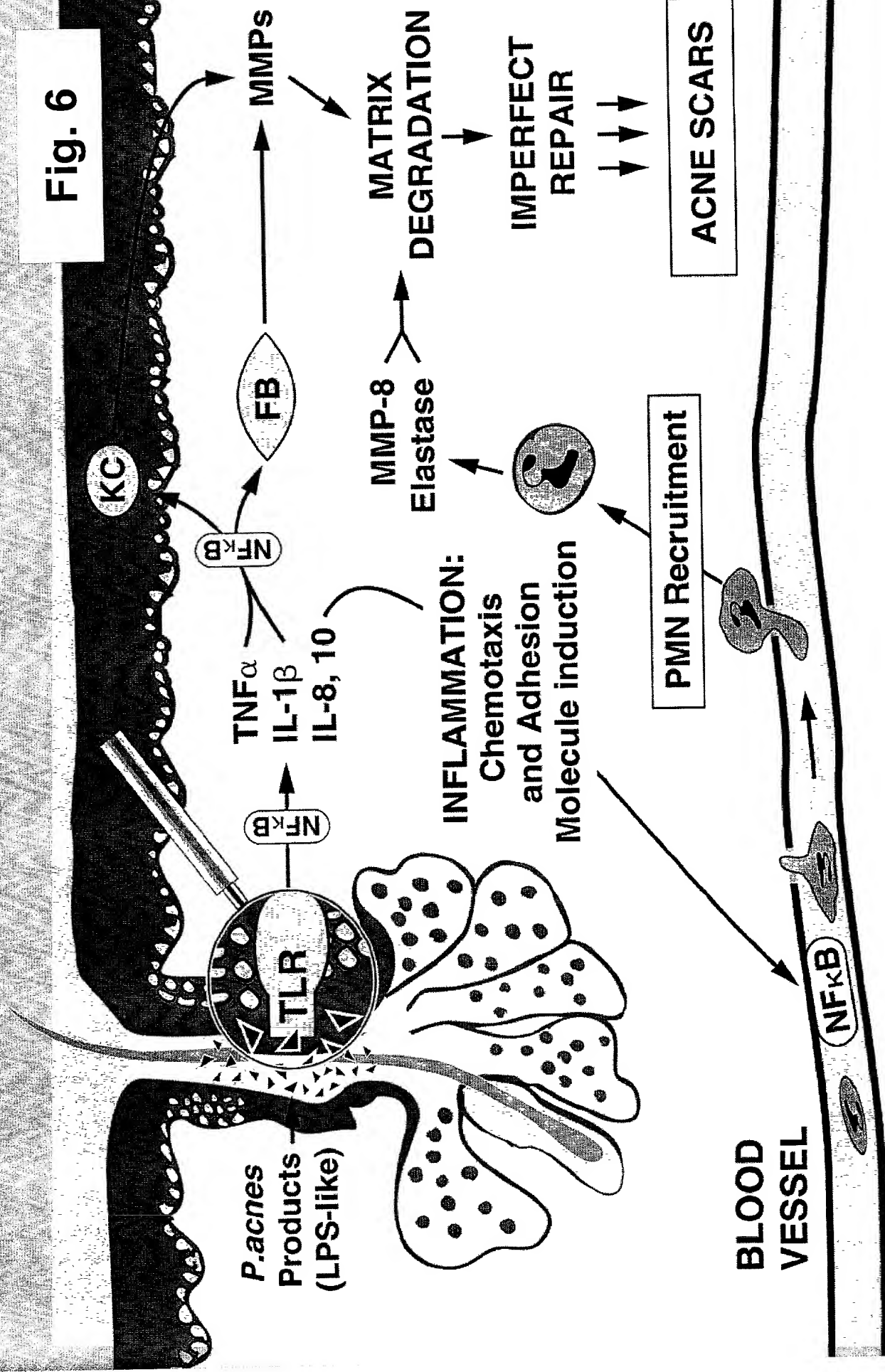

FIGURE 7A
Fig. 7A

**NO TREATMENT
UNINVOLVED**



**NO TREATMENT
INVOLVED**



C1006

AG3340

GM1489

GM6001

Fig. 7C

Fig. 7D

Fig. 7E

Fig. 7F

N = 4

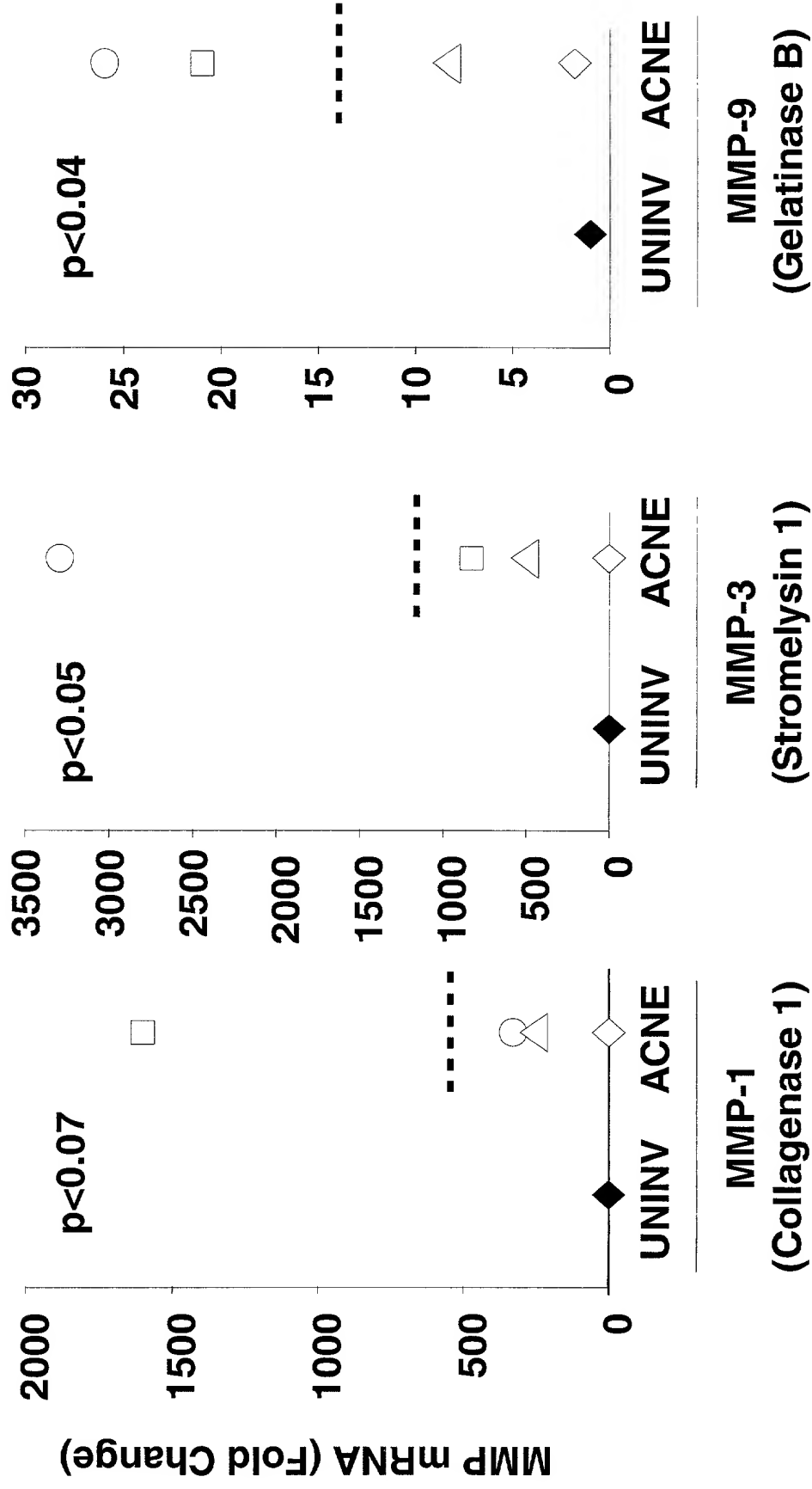

Fig. 8A

N = 4

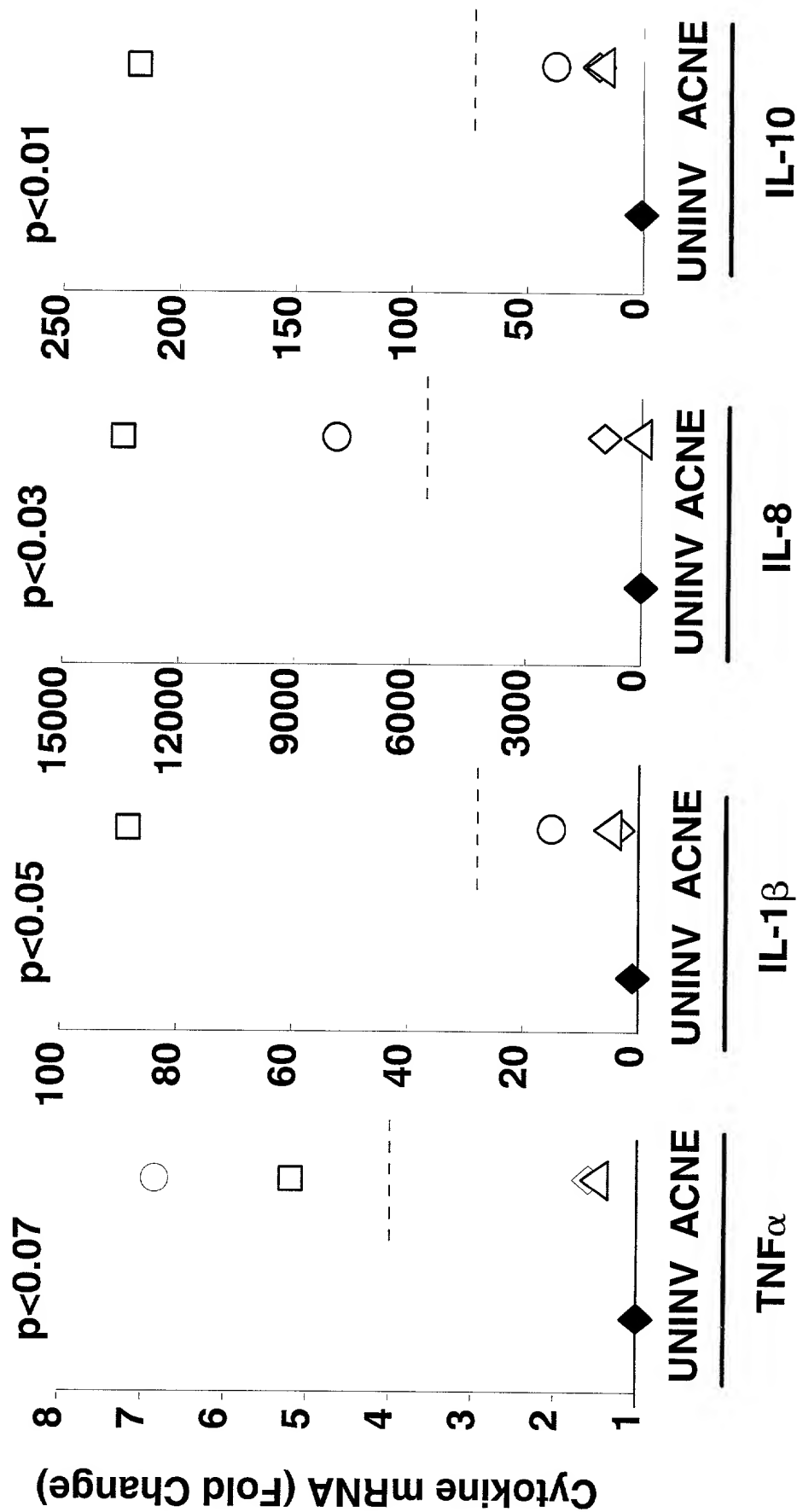

Fig. 8B

Fig. 9A

Fig. 9B

